SYSTEM ANATOMY

HEAD AND NECK

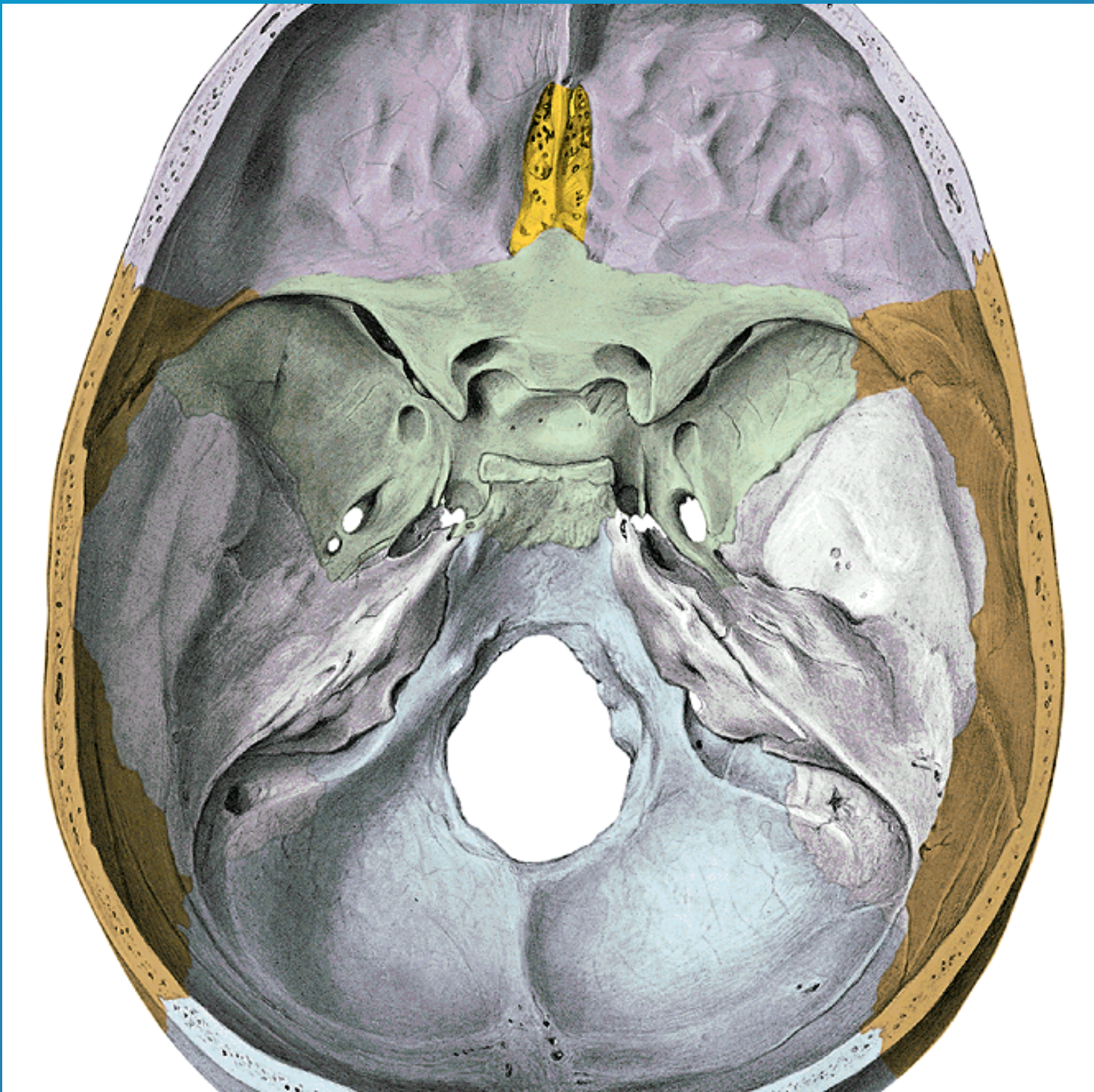

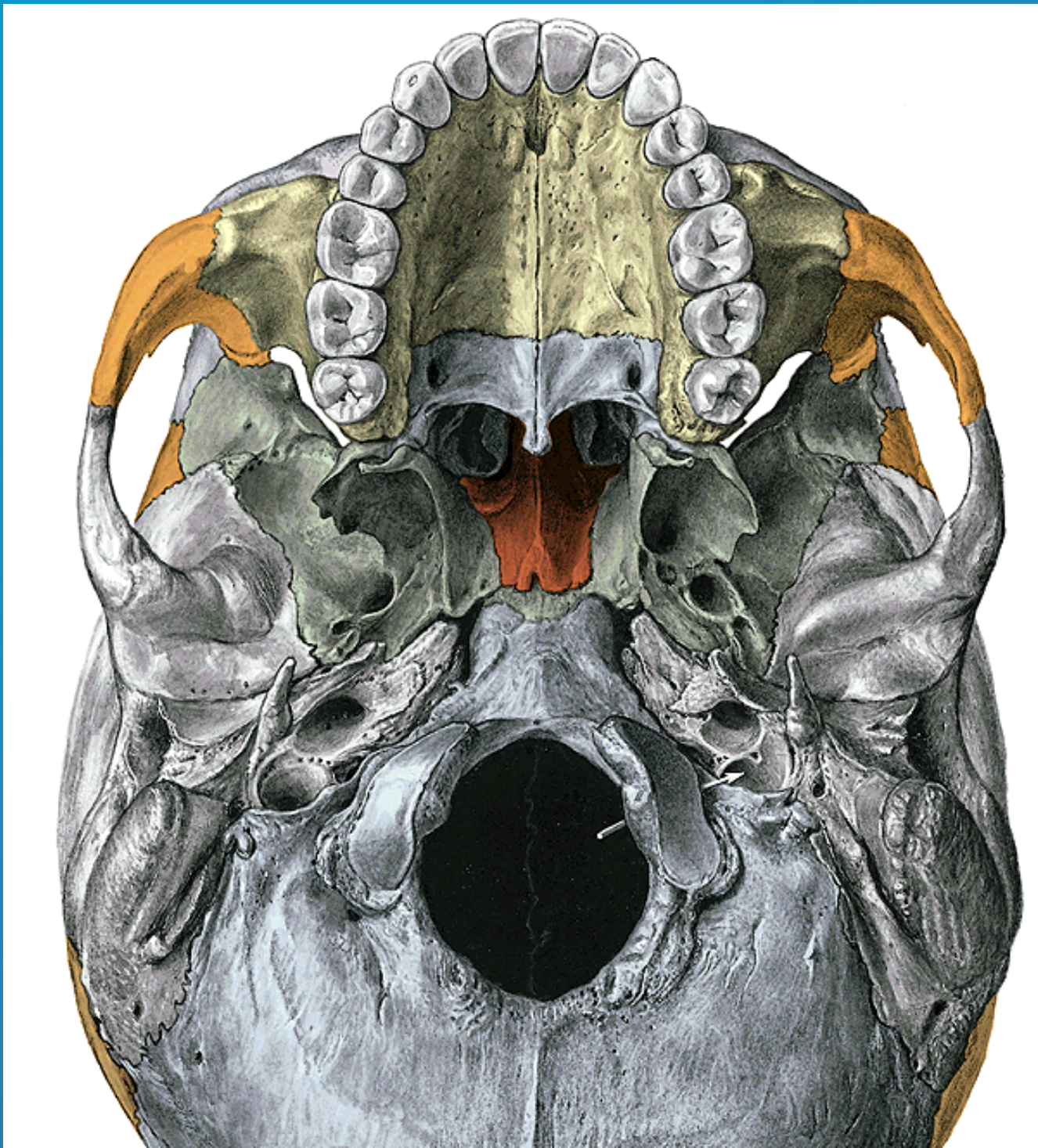

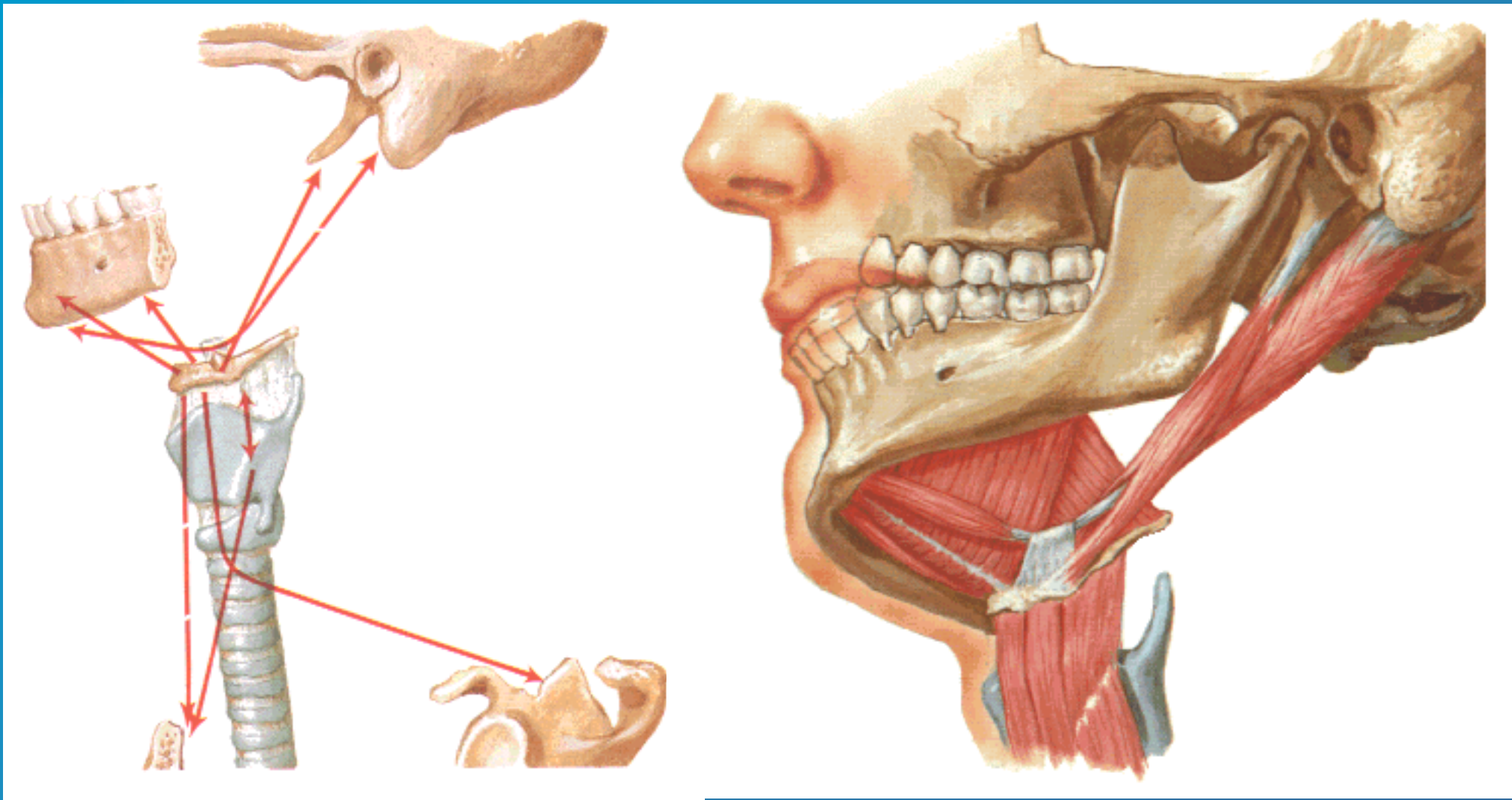

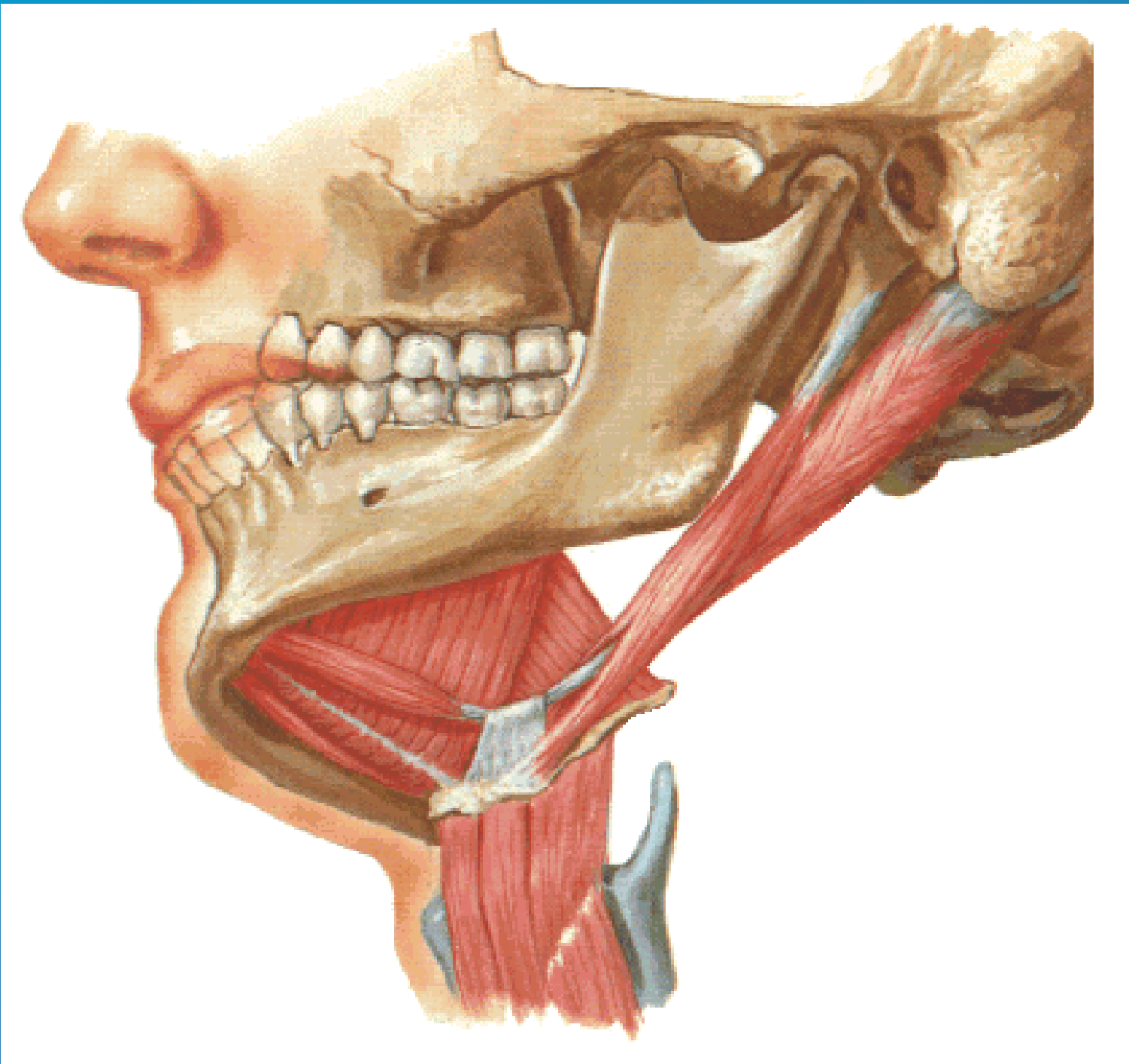

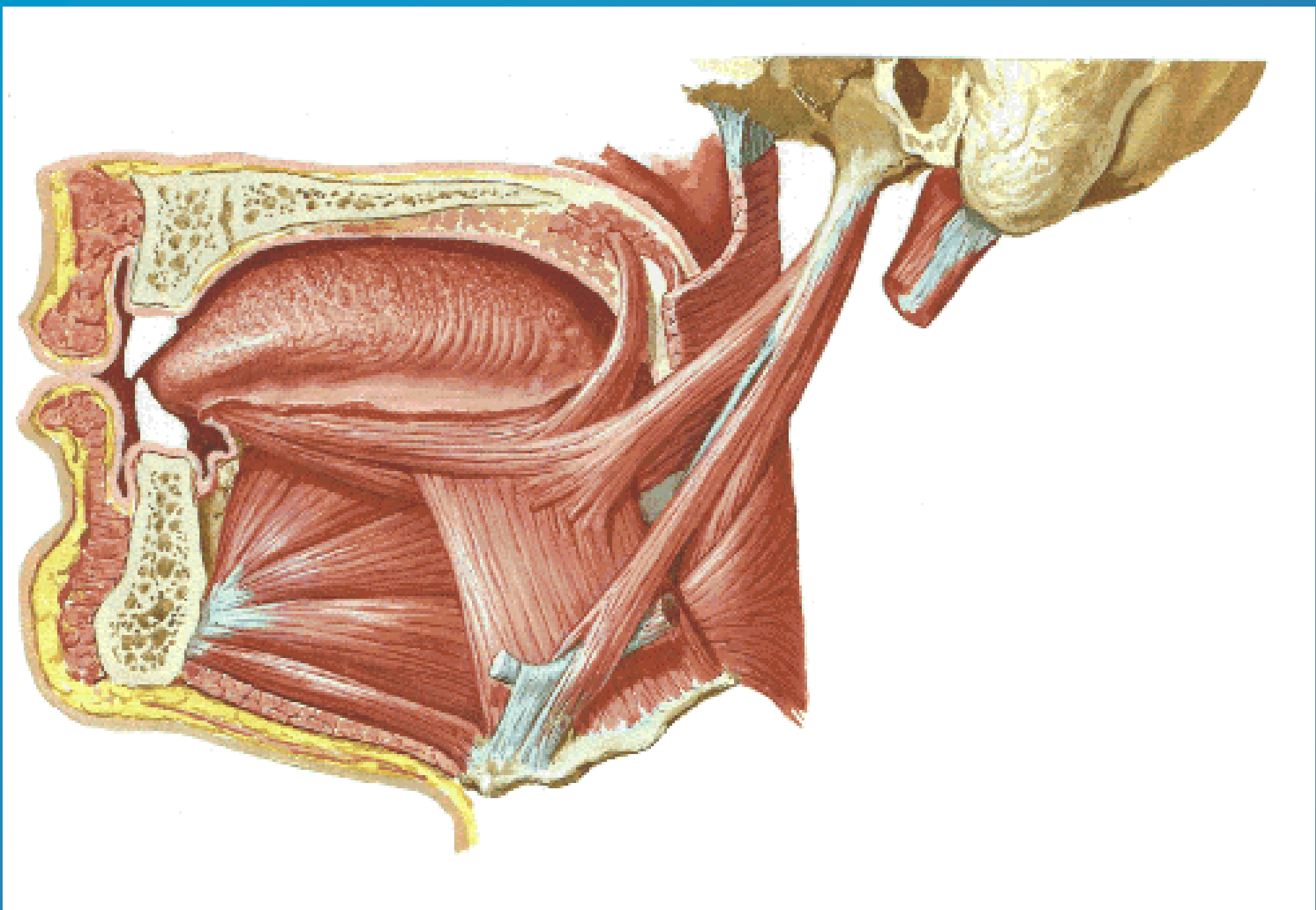

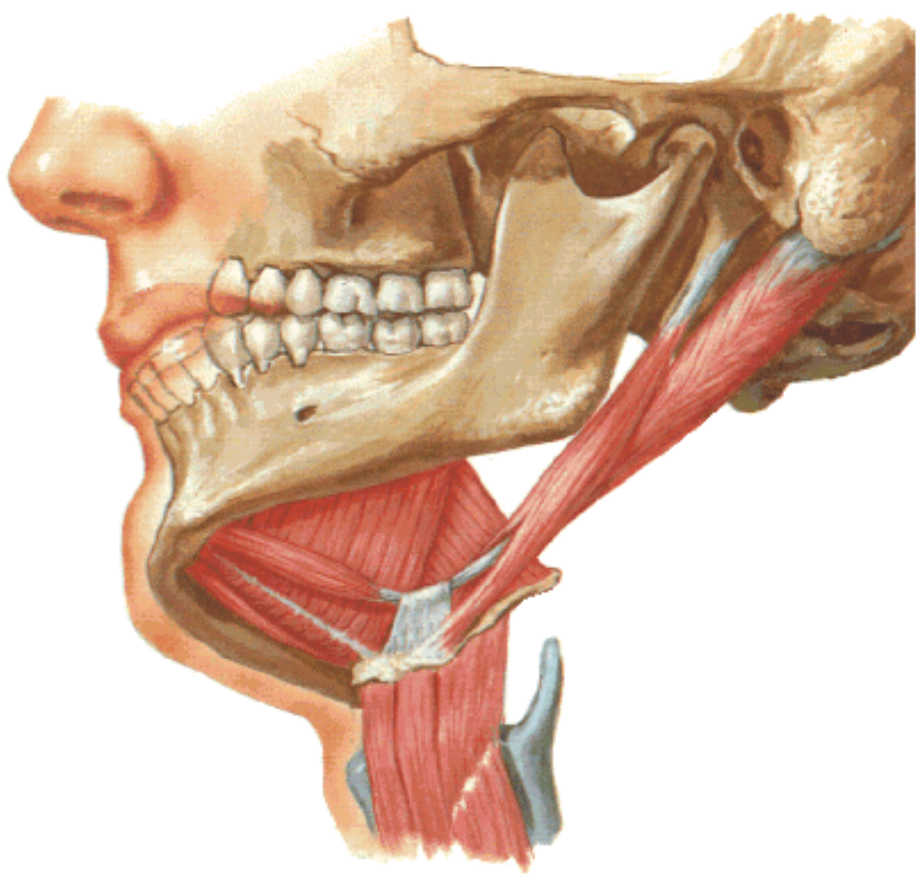

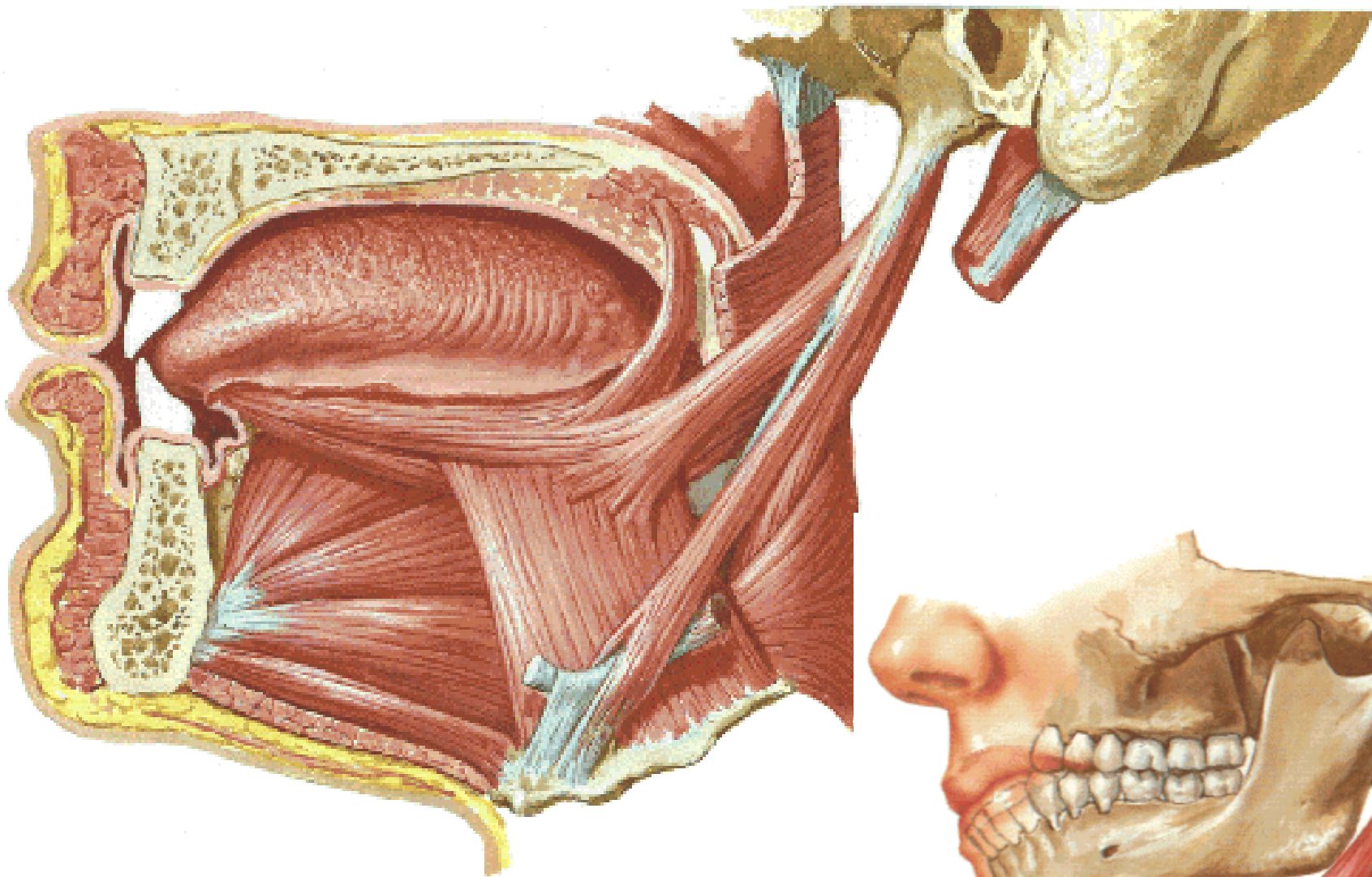

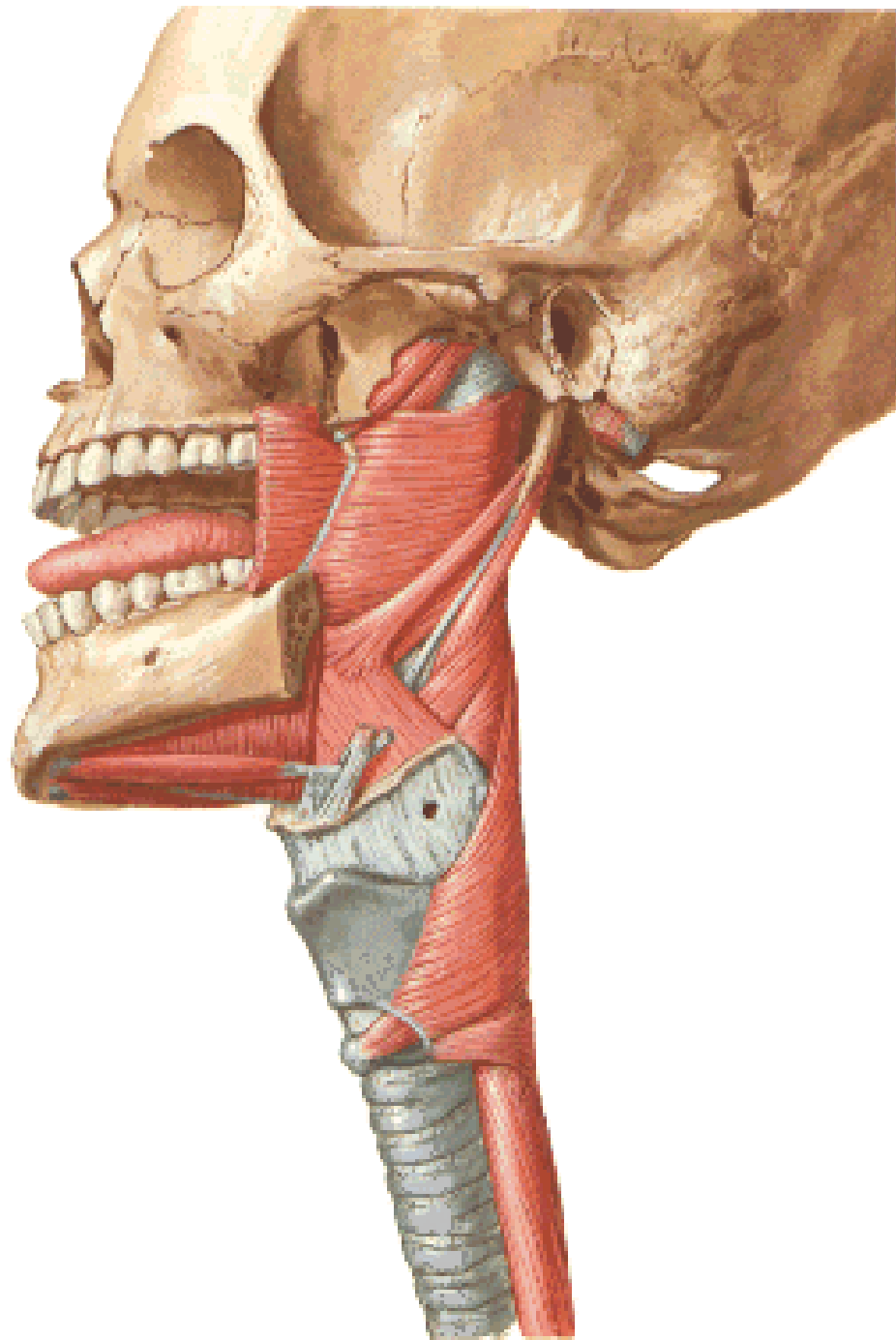

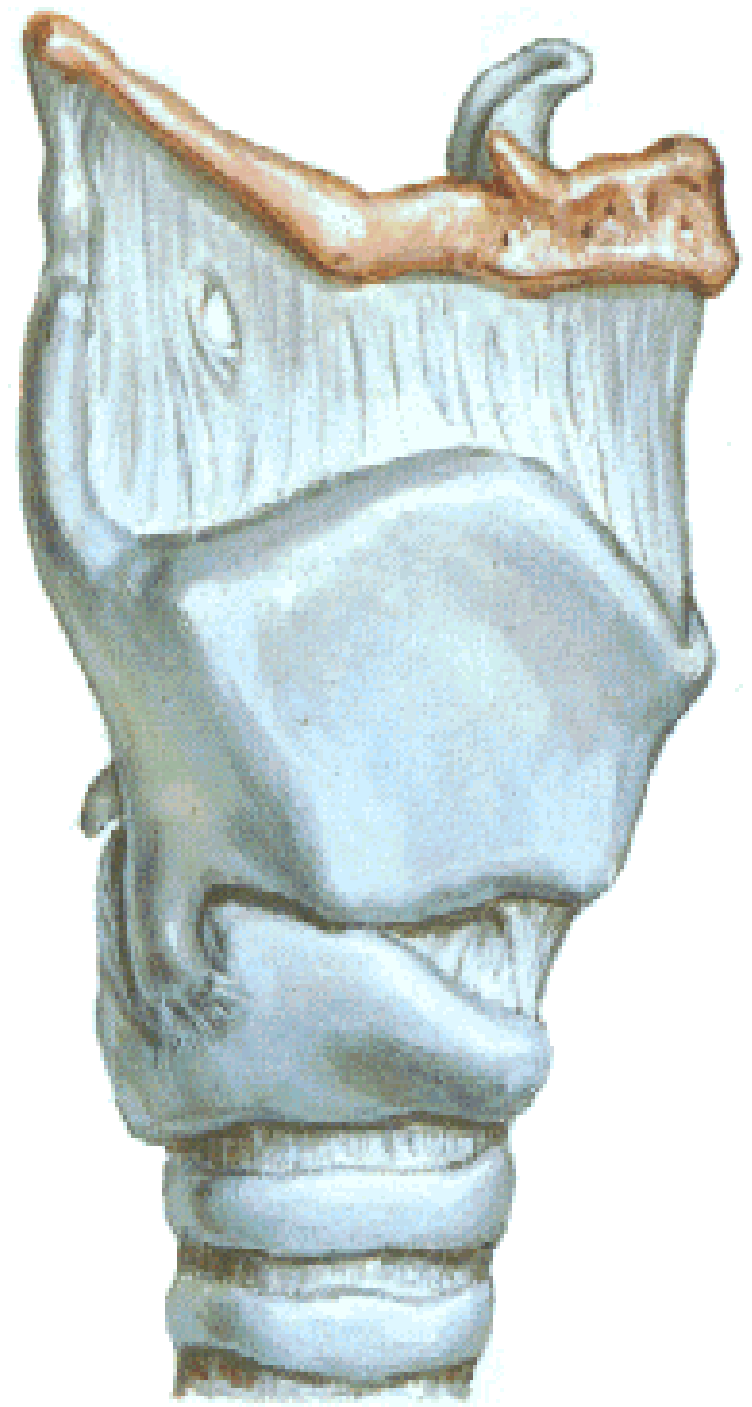

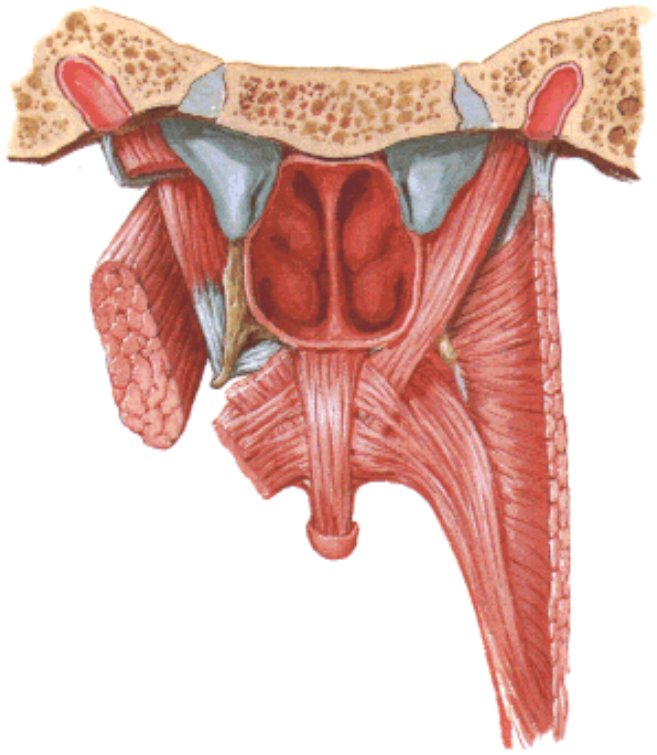

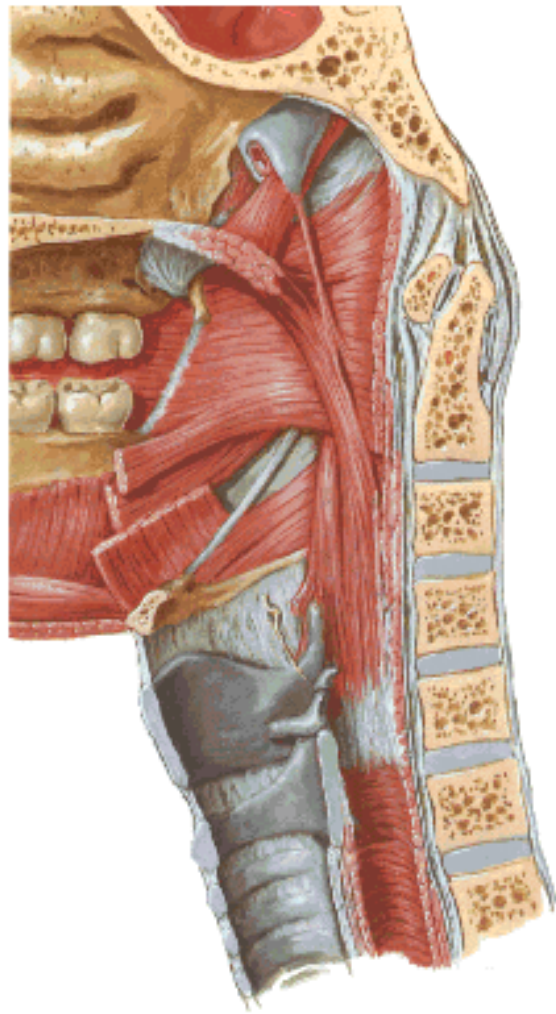

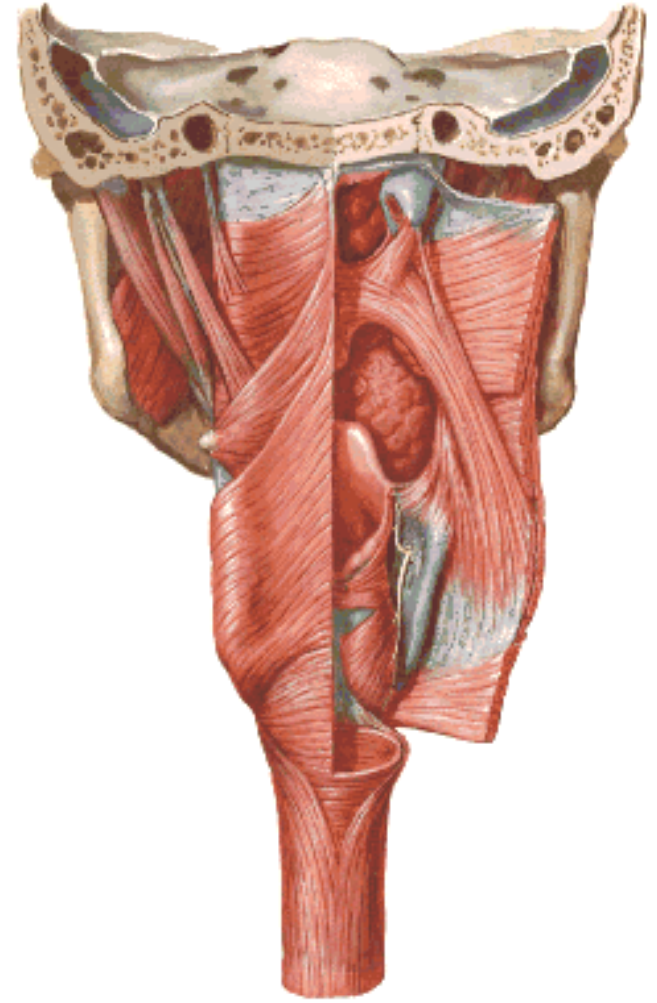

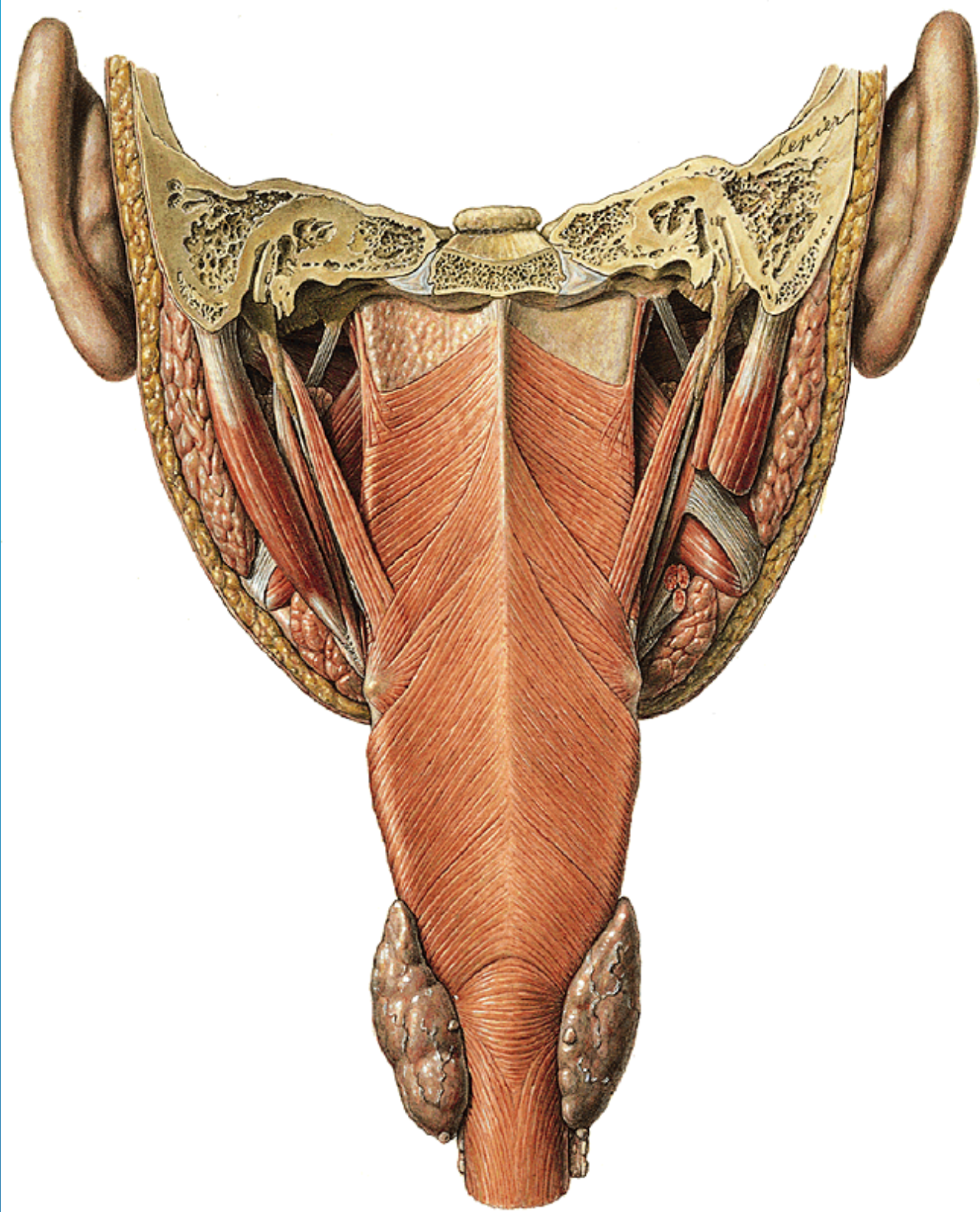

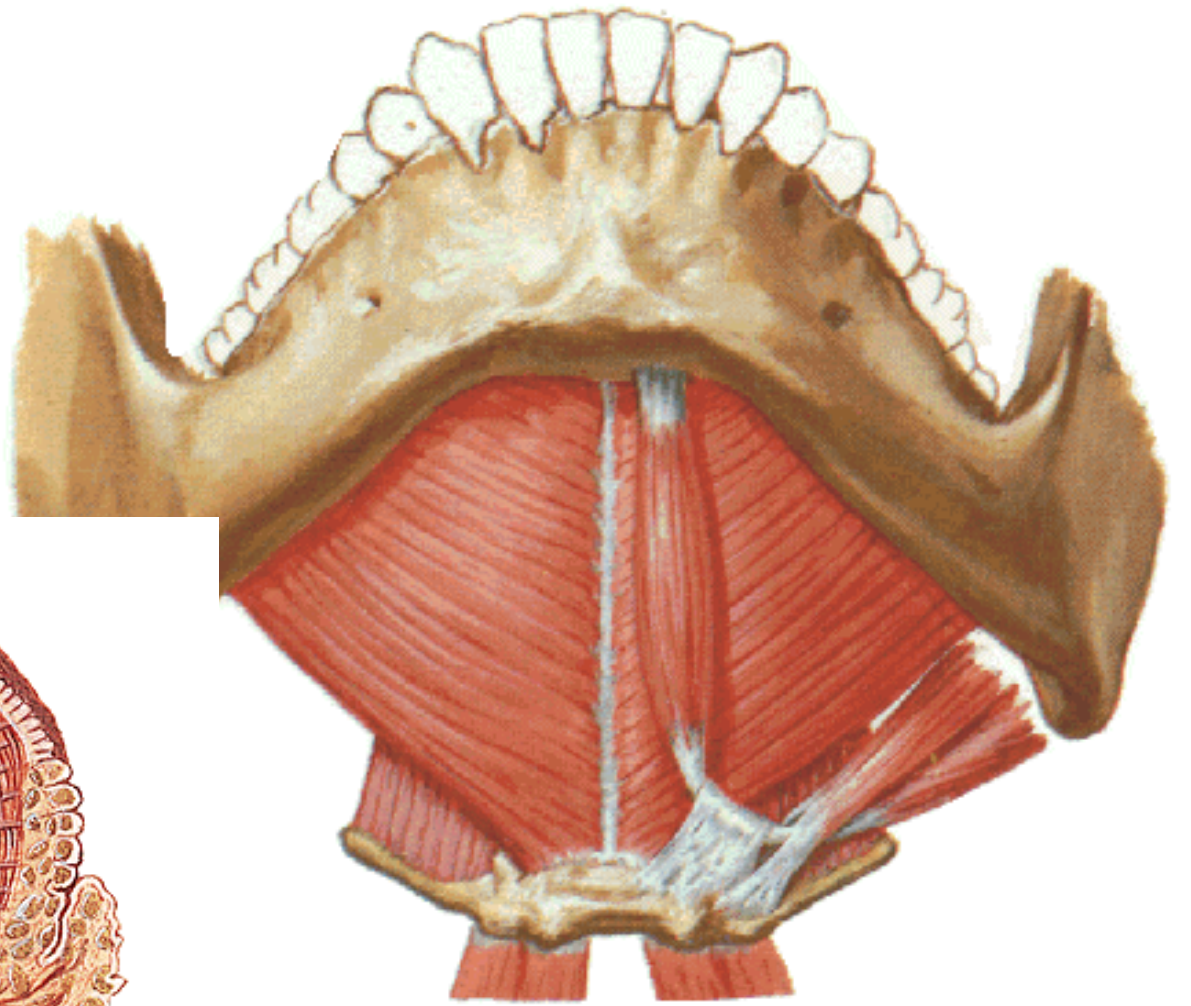

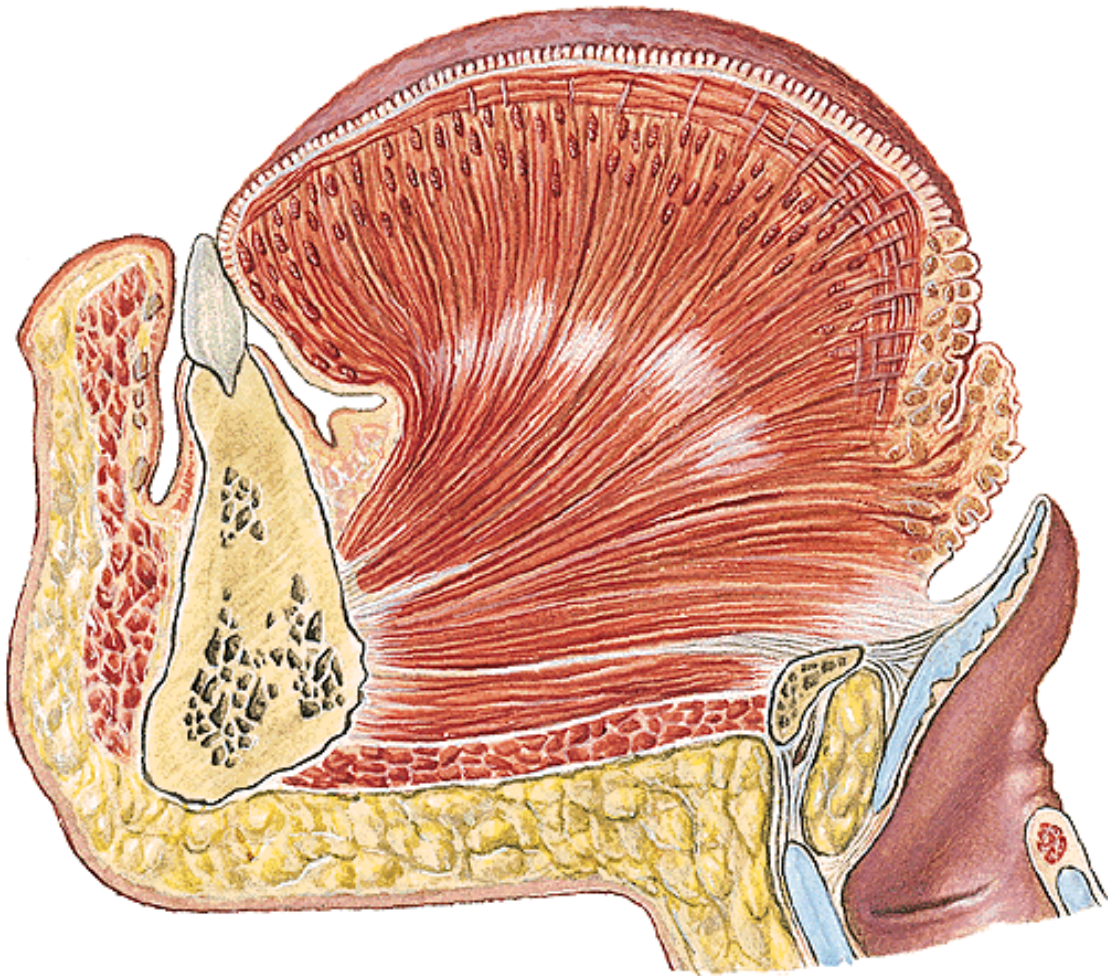

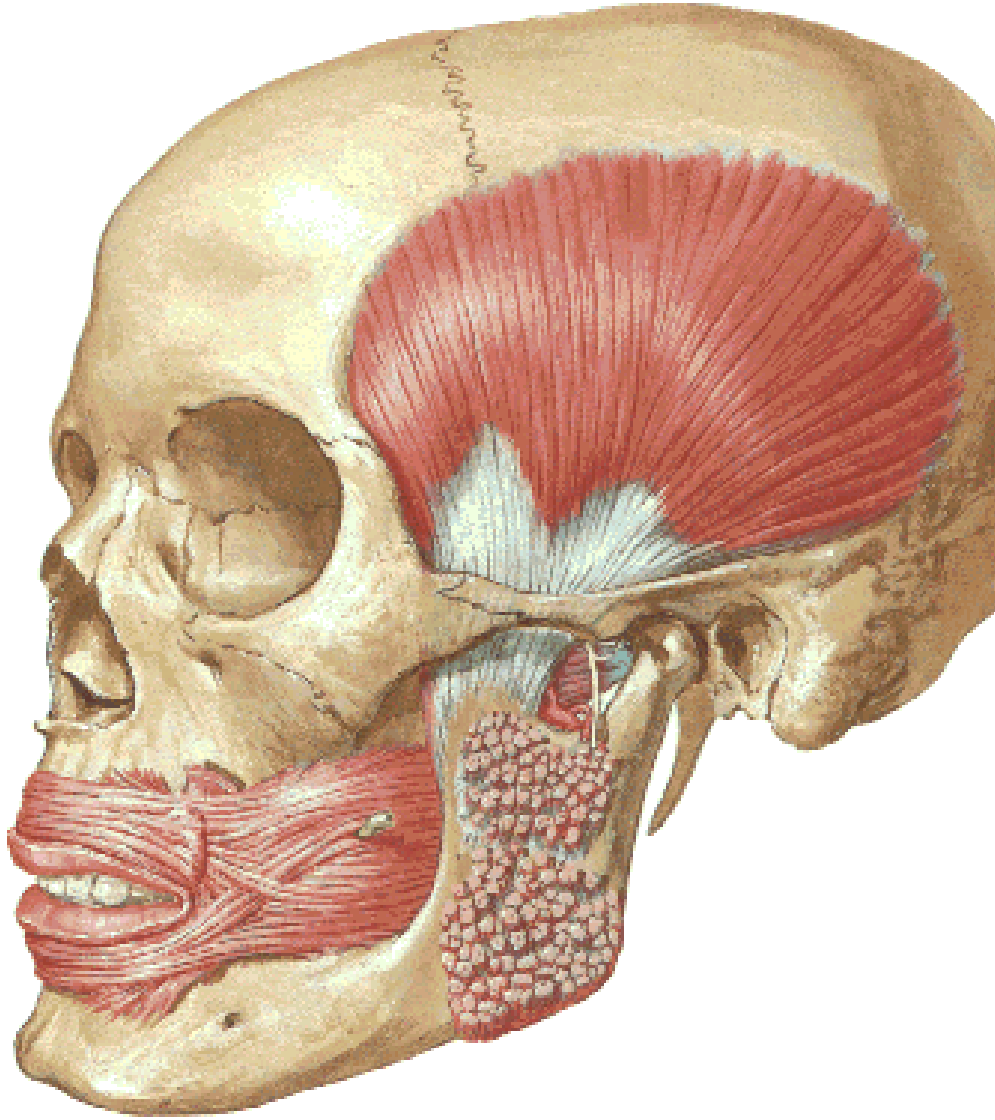

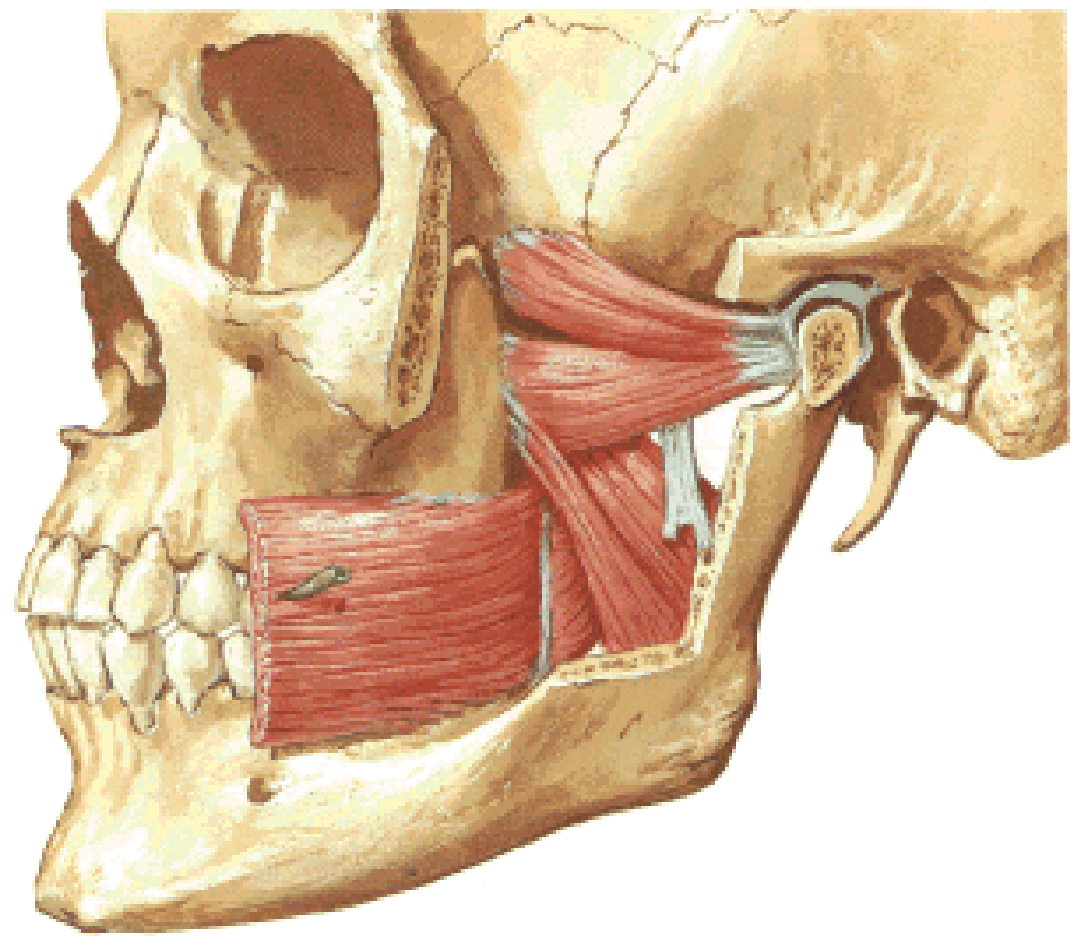

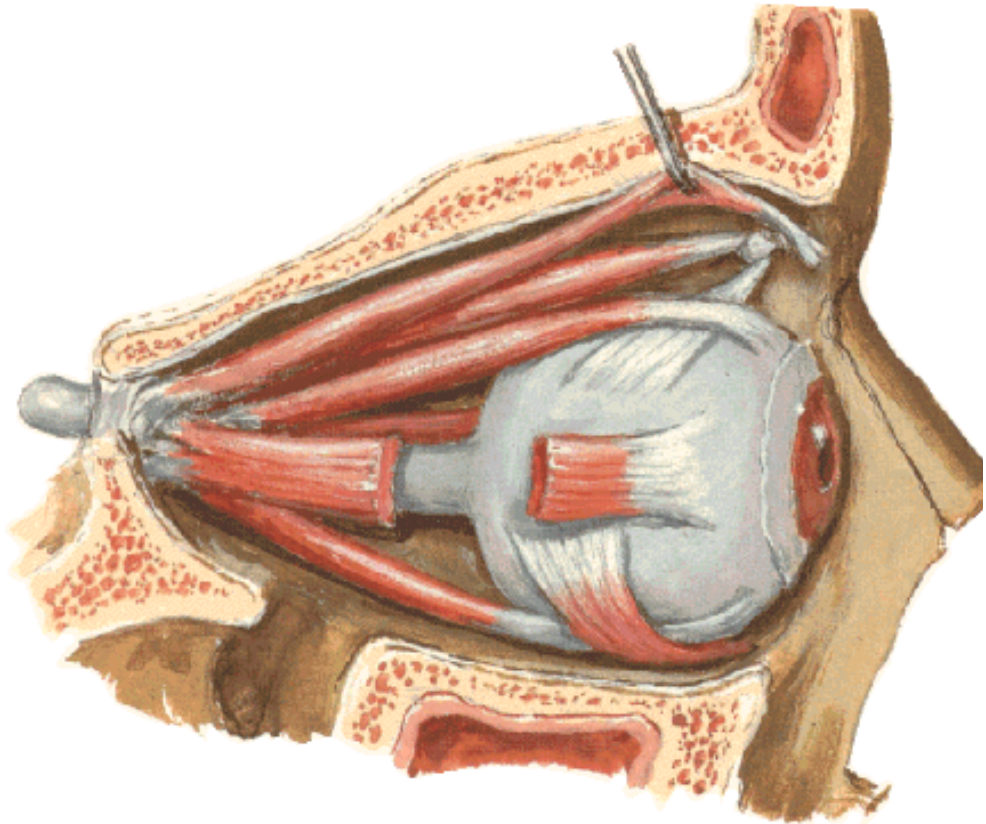

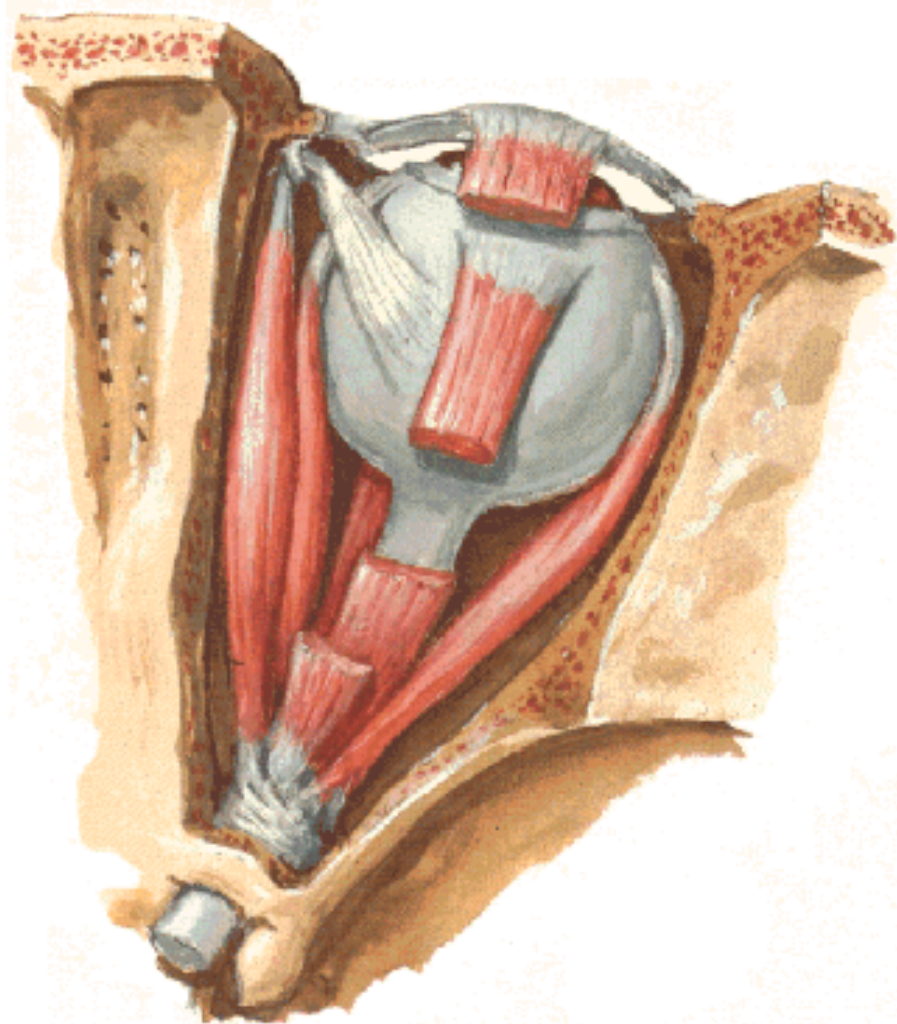

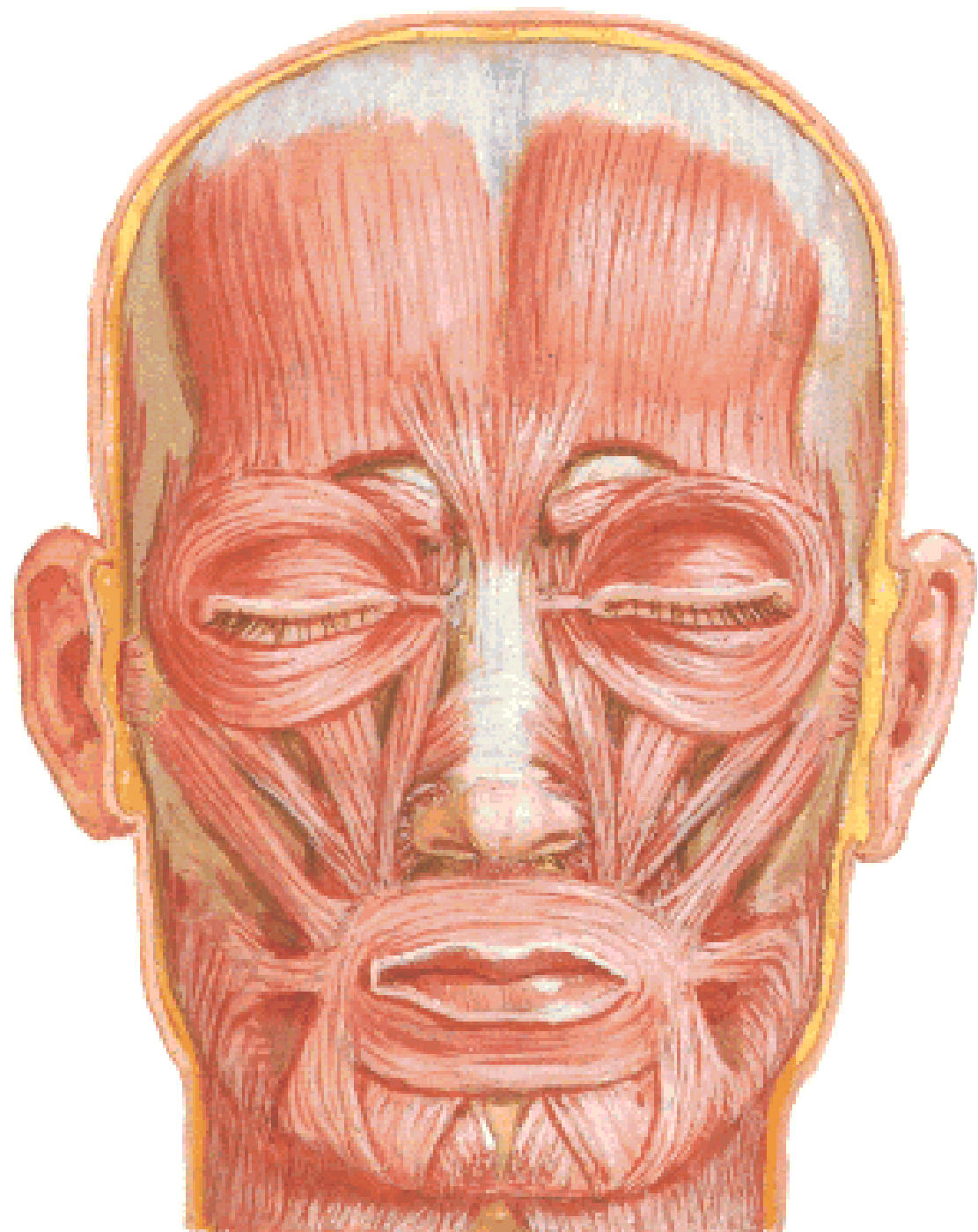

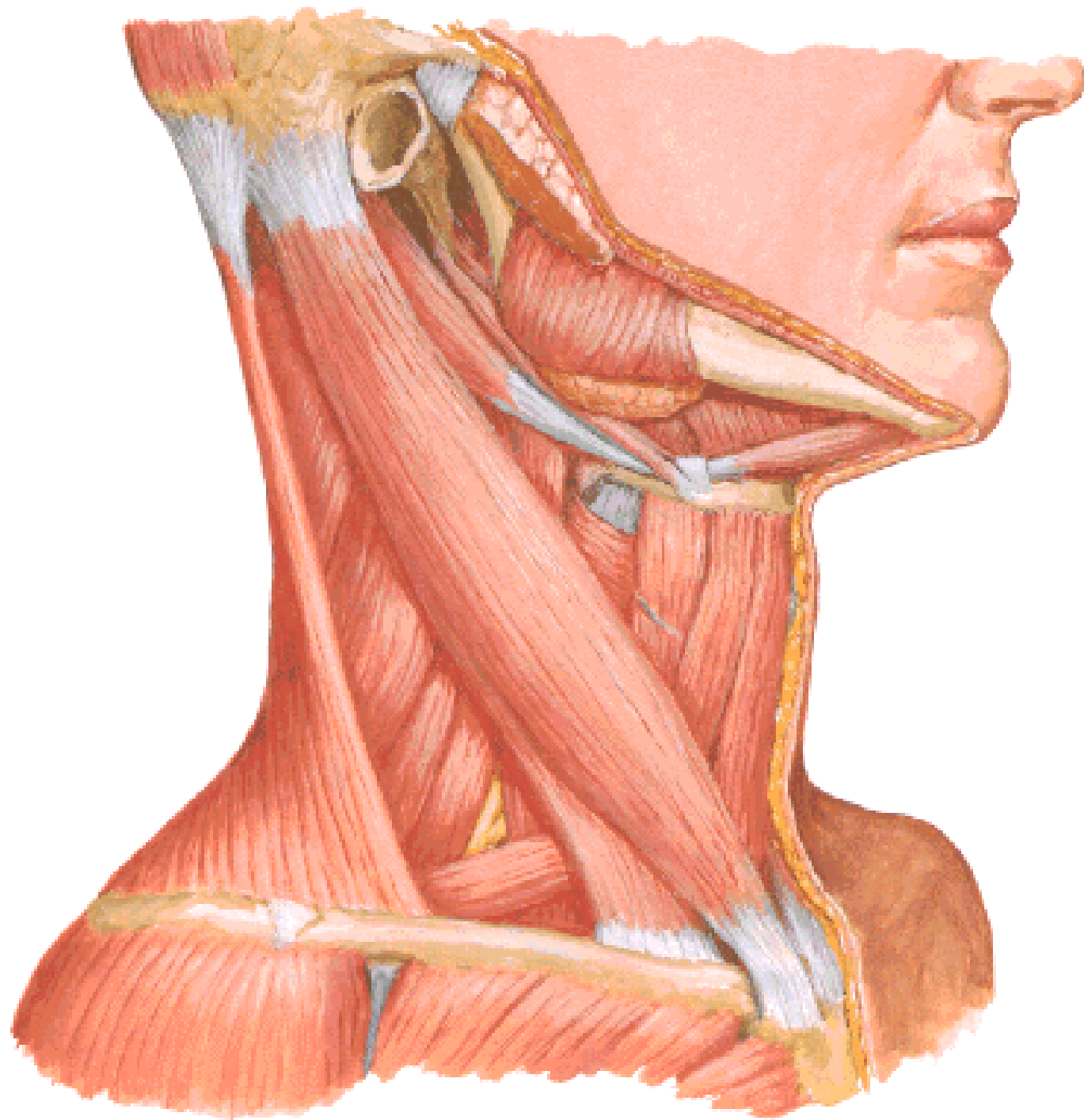

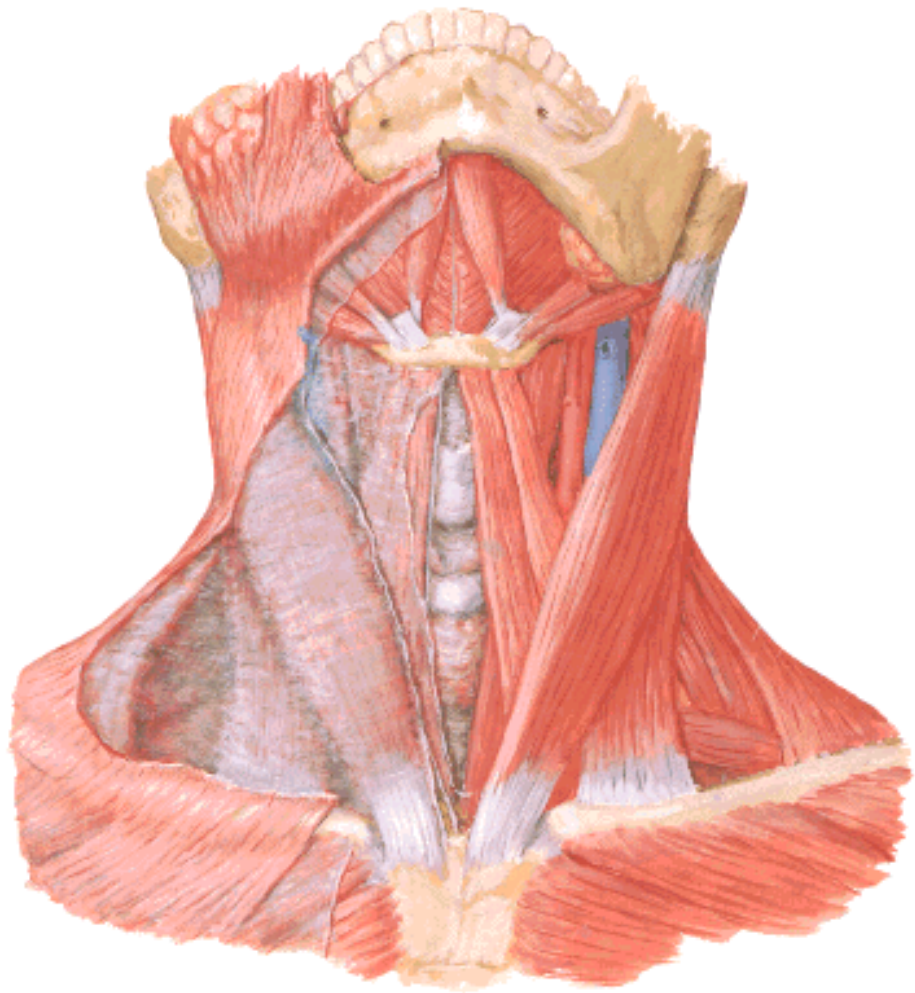

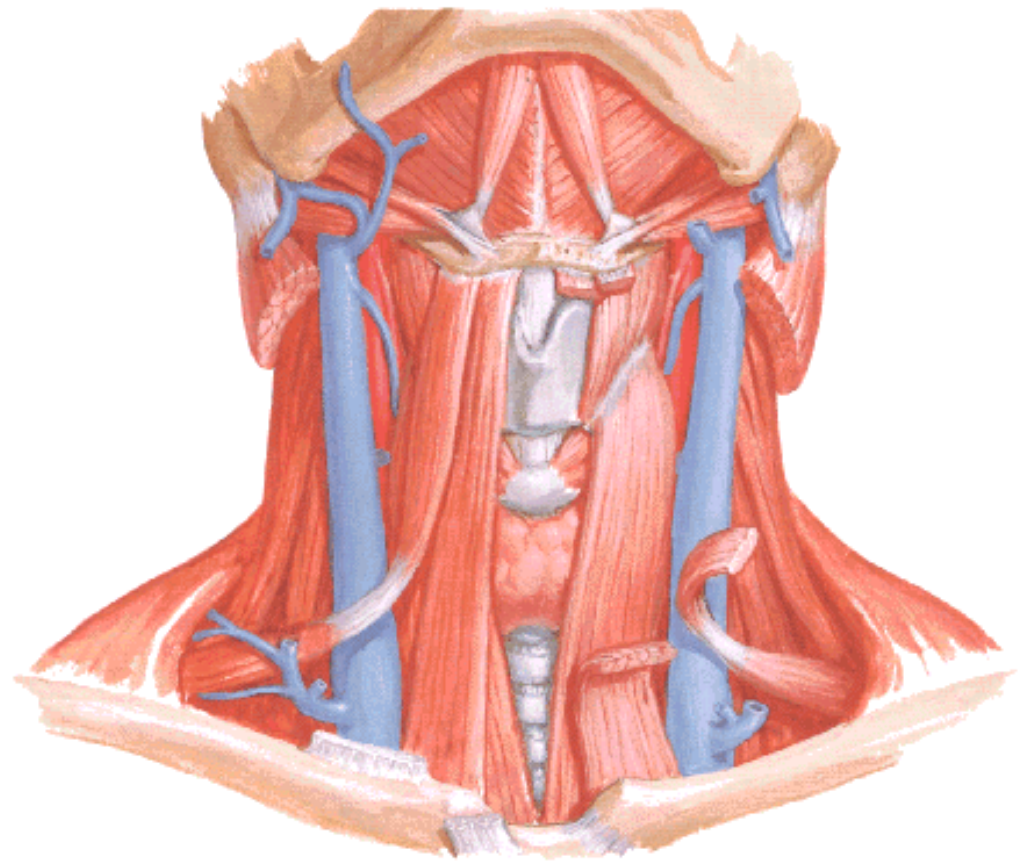

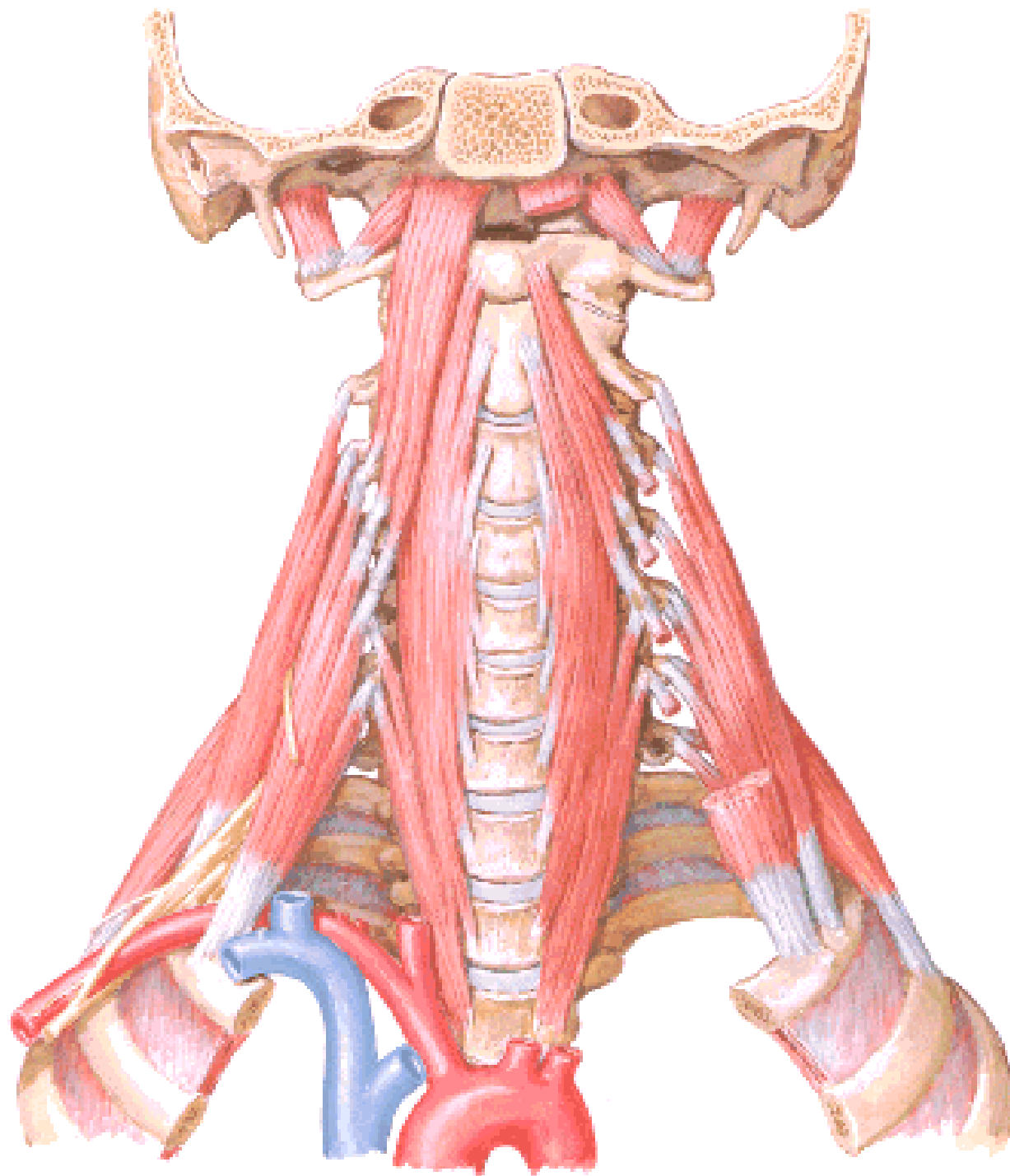

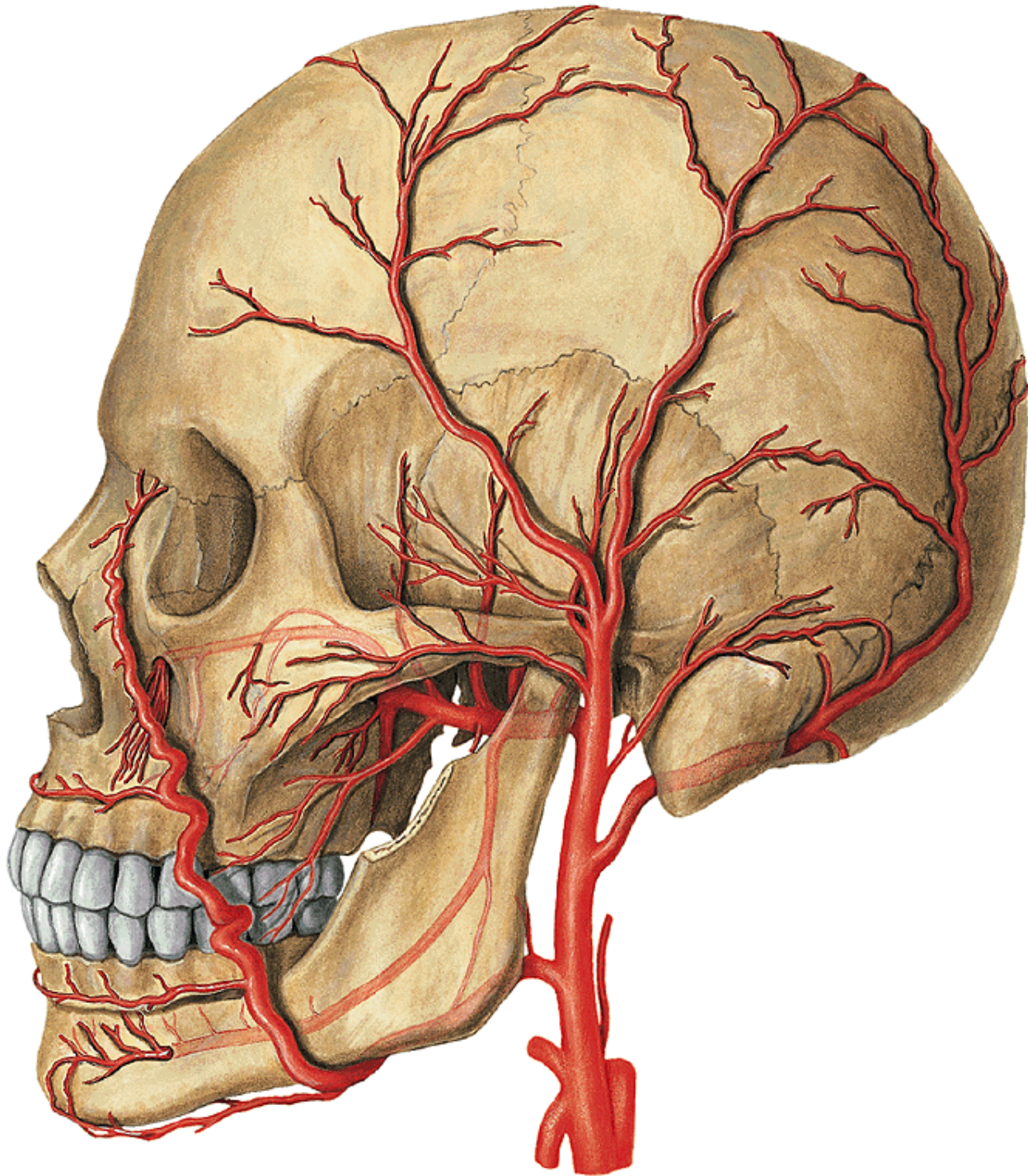

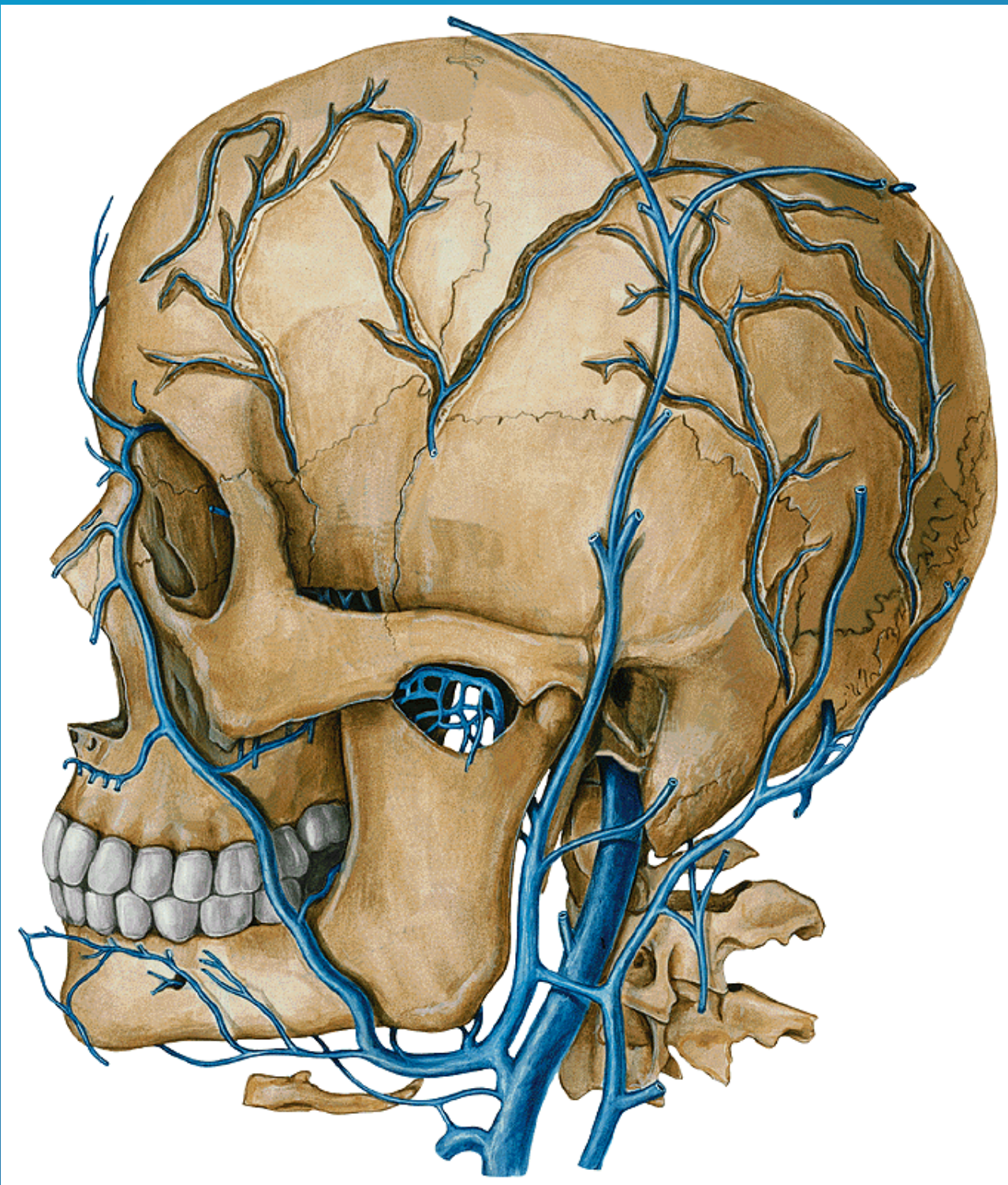

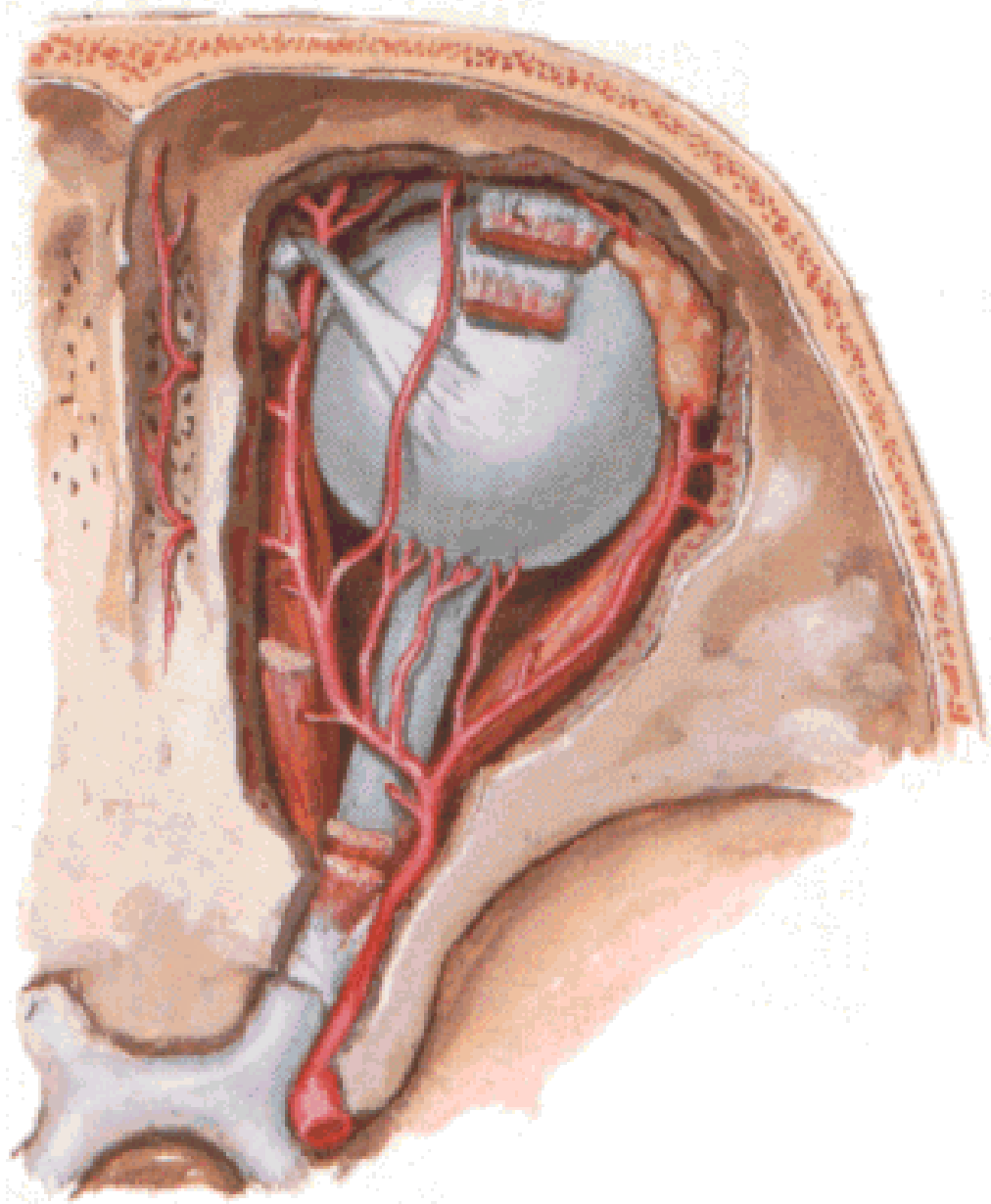

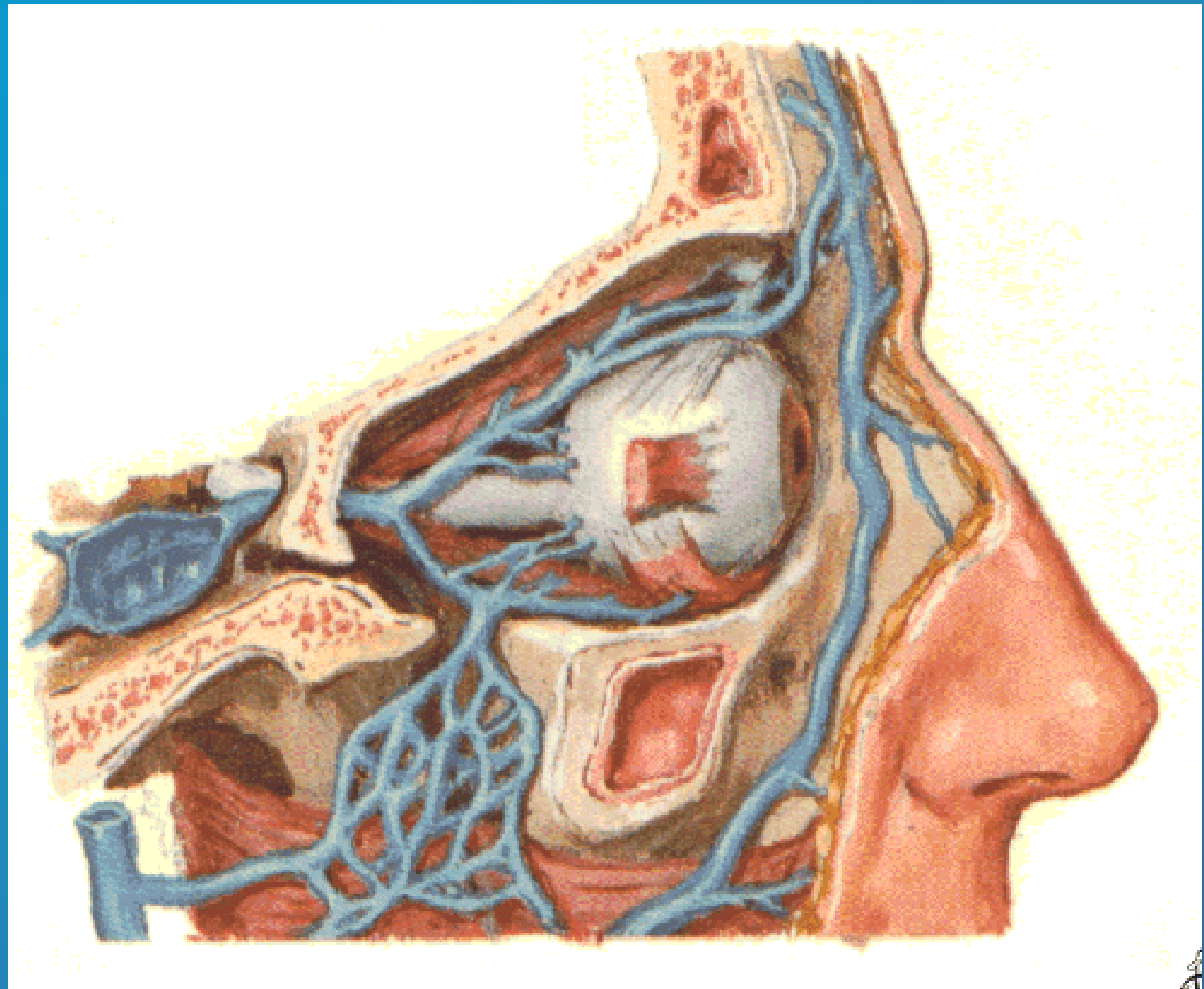

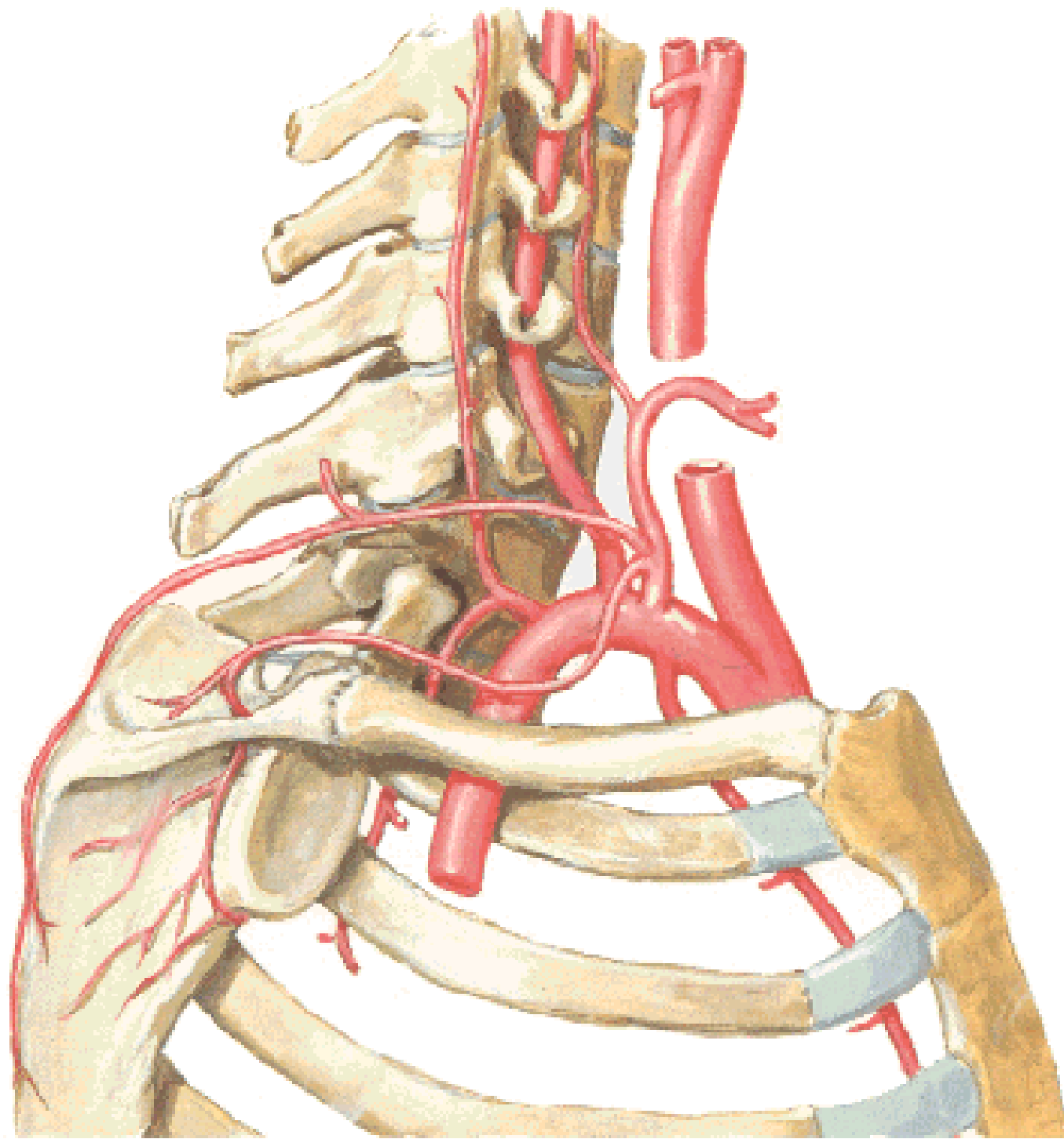

Cranial Nerves [Motor and Sensory Distribution]

