Feneis, Pocket Atlas of Human Anatomy © 2000 Thieme  
All rights reserved. Usage subject to terms and conditions of license.



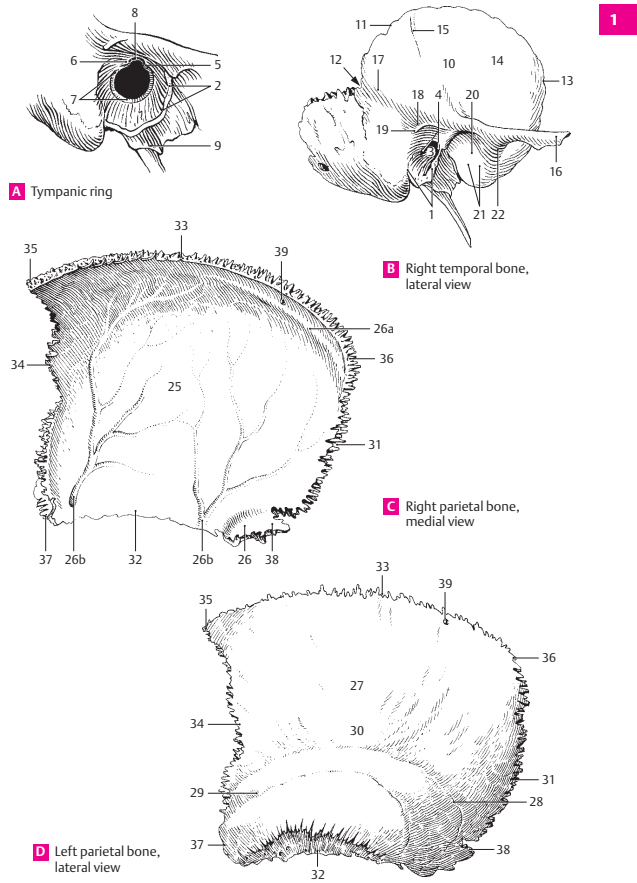

Feneis, Pocket Atlas of Human Anatomy © 2000 Thieme  
All rights reserved. Usage subject to terms and conditions of license.



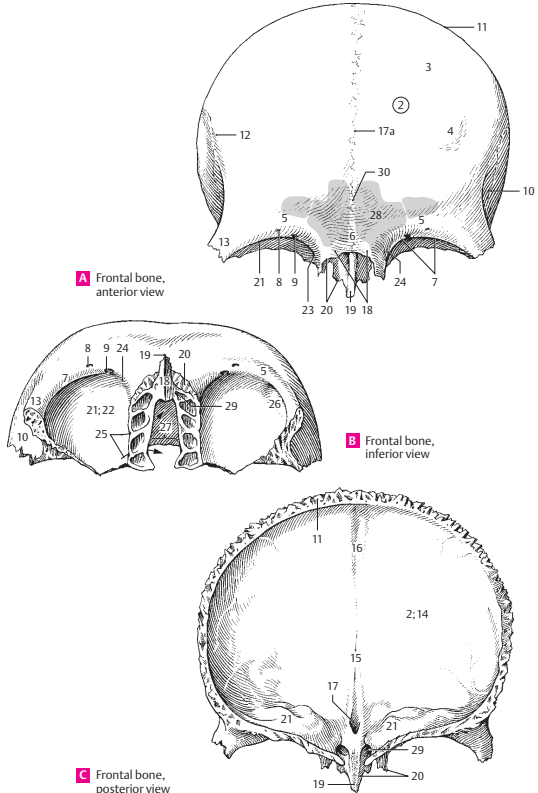

Feneis, Pocket Atlas of Human Anatomy © 2000 Thieme  
All rights reserved. Usage subject to terms and conditions of license.



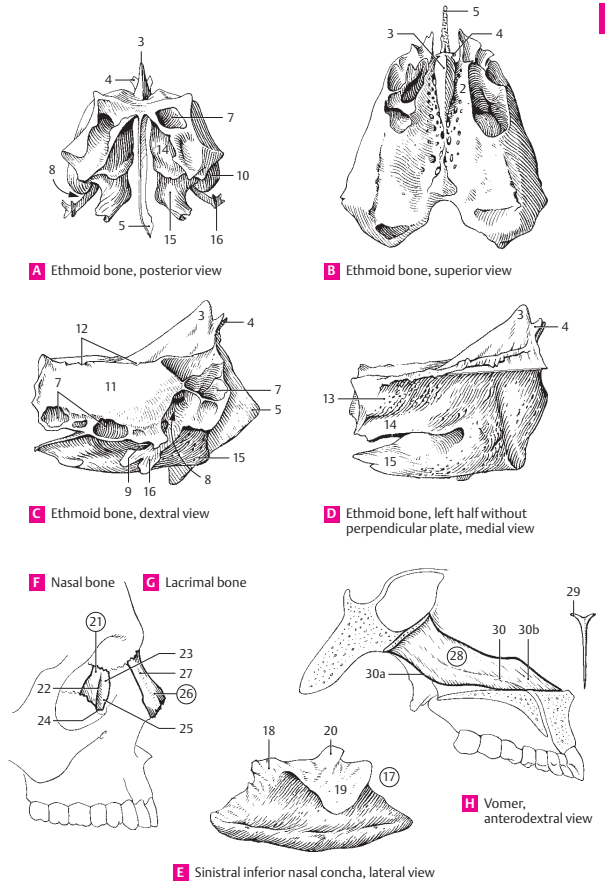

Feneis, Pocket Atlas of Human Anatomy © 2000 Thieme  
All rights reserved. Usage subject to terms and conditions of license.

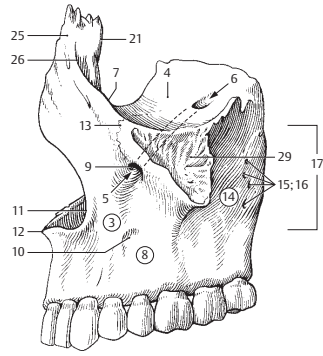

A Left maxilla, lateral view

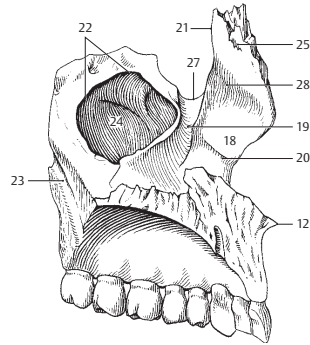

B Left maxilla, medial view

Feneis, Pocket Atlas of Human Anatomy © 2000 Thieme  
All rights reserved. Usage subject to terms and conditions of license.



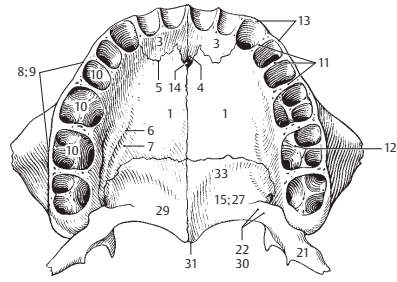

A Hard palate, view from below



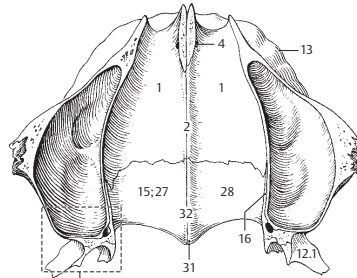

B Hard palate and maxillary sinuses (opened), superior view



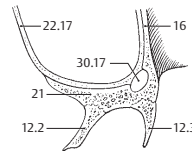

C Schematic segment of B

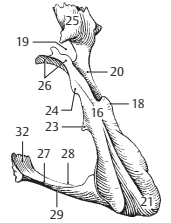

D Right palatine bone, posterolateral view

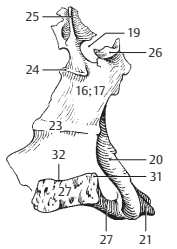

E Right palatine bone, medial view

Feneis, Pocket Atlas of Human Anatomy © 2000 Thieme  
All rights reserved. Usage subject to terms and conditions of license.



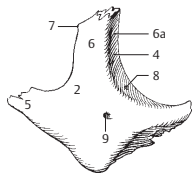

A Zygomatic bone, lateral view



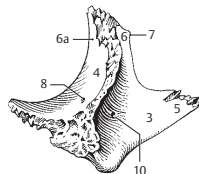

B Zygomatic bone, medial view



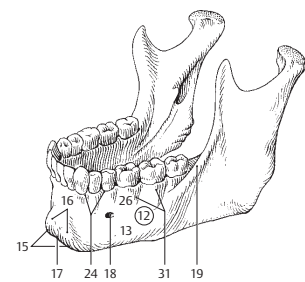

C Mandible

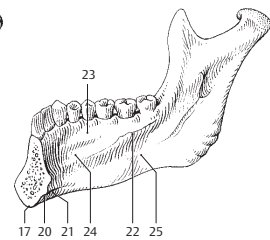

D Mandible, medial view

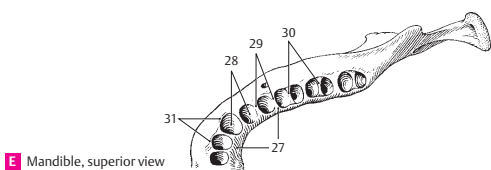

E Mandible, superior view

Feneis, Pocket Atlas of Human Anatomy © 2000 Thieme  
All rights reserved. Usage subject to terms and conditions of license.



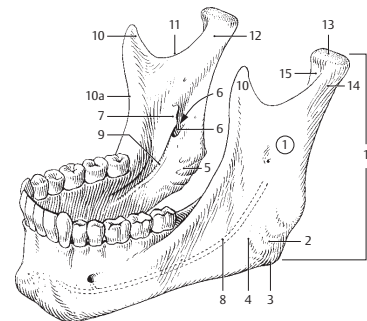

A Mandible



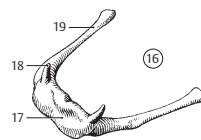

B Hyoid bone, anteroseuperior view



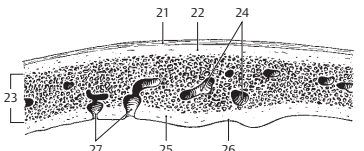

C Cross section of skull cap segment



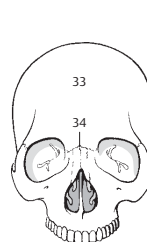

D Norma facialis



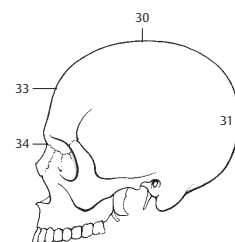

E Norma lateralis



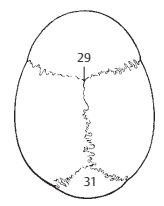

F Norma verticalis

Feneis, Pocket Atlas of Human Anatomy © 2000 Thieme  
All rights reserved. Usage subject to terms and conditions of license.